

Obstetric Case 5 June 2022

Clinical details:
26 year old female.
Anomaly scan.

THE BRITISH MEDICAL ULTRASOUND SOCIETY

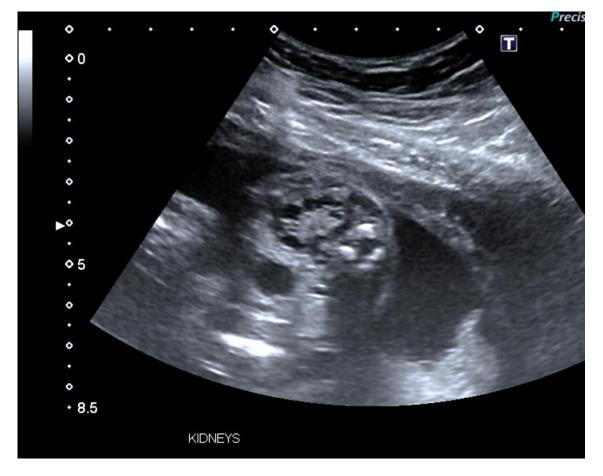

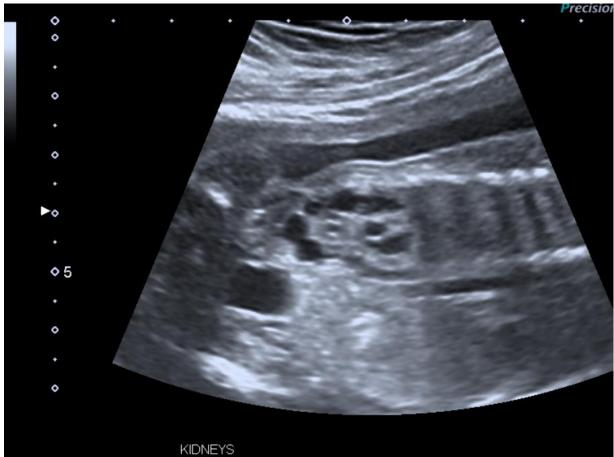

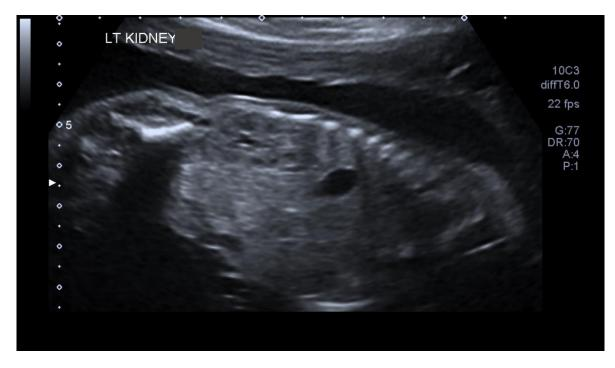

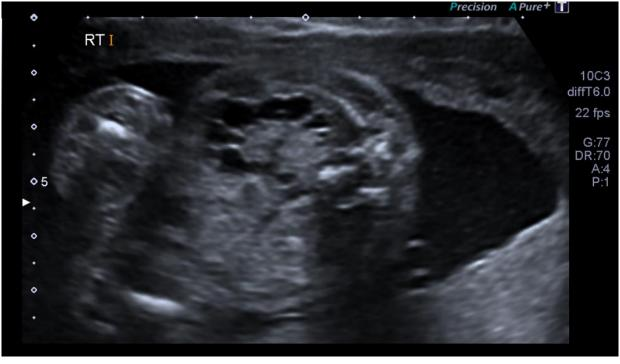

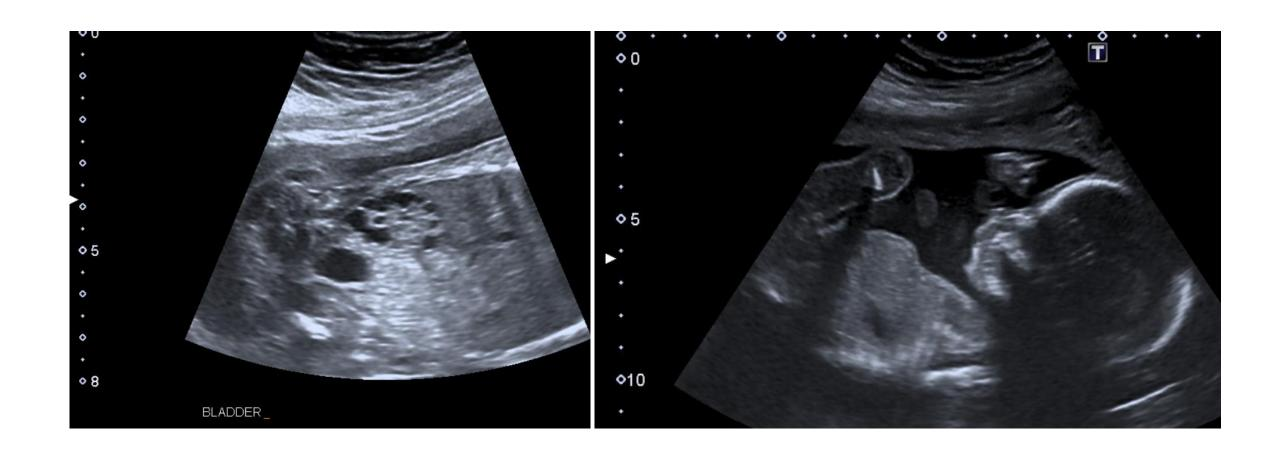

Consider the following questions:

- 1. Describe this abnormality think about other considerations that need to be taken into account in this case
- 2. What is the diagnosis?
- 2. Is there an association with chromosomal conditions?



Do not progress to next slide until you have attempted to answer the previous questions.

Question 1

The right kidney contains multiple non-communicating cysts of varying sizes.

Normal and filled bladder.

No evidence of oligohydramnios.

Question 2

Unilateral multicystic dysplastic kidney Question 3

Rarely associated with chromosomal anomalies when unilateral, however there may be some autosomal genetic dominance



Multicystic Dysplastic Kidney (MCDK) Fact File

- Affects 1 in 4,300 pregnancies
- In cases where only one kidney is affected, the infant can live a normal non-restricted life. A multicystic dysplastic kidney is usually non-functioning, so quality of life is affected only if the contralateral kidney becomes compromised.
- The MCDK often atrophies by 20% after 1 year and by 50% within 5 years.
- More common in males and more commonly affects the left kidney.